Sheep Heart Dissection Video

Fibrous pericardium

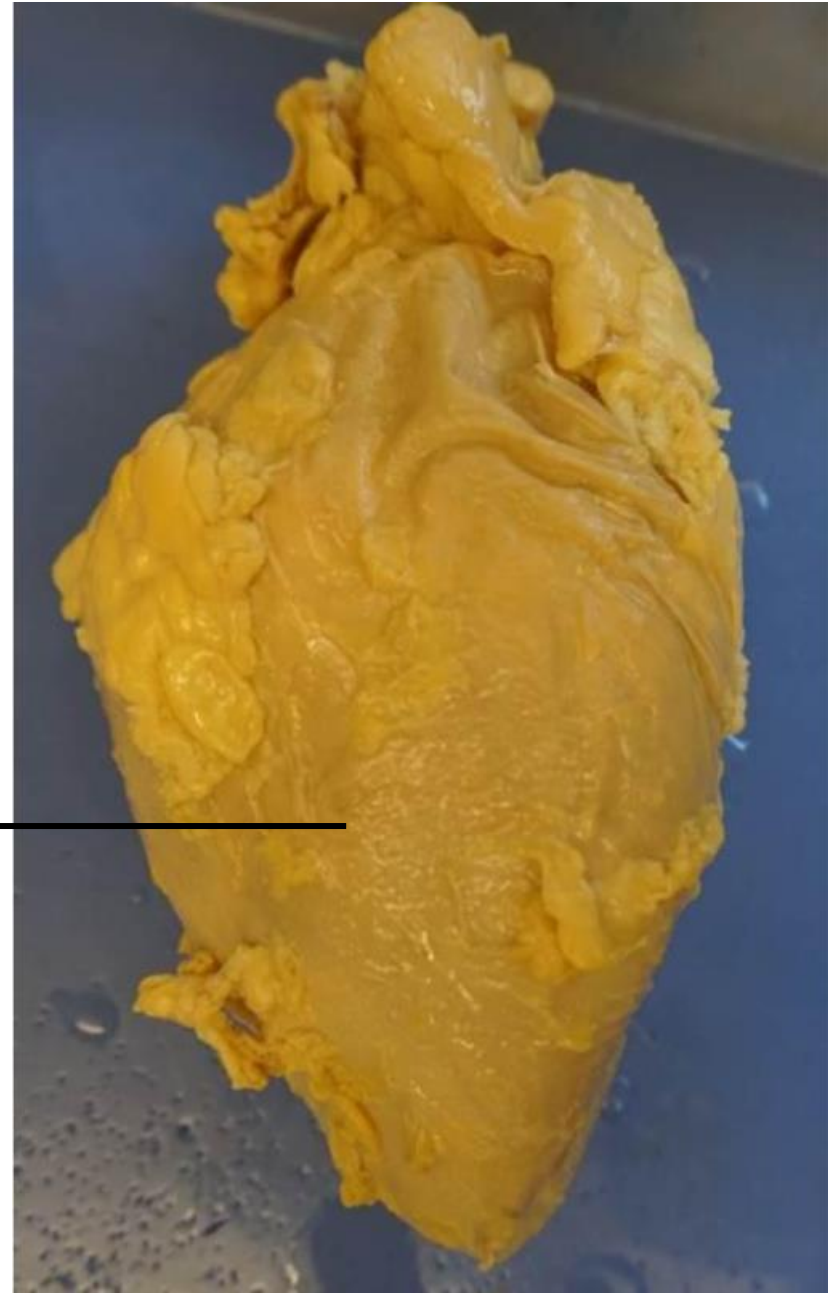

Visceral pericardium
(epicardium)

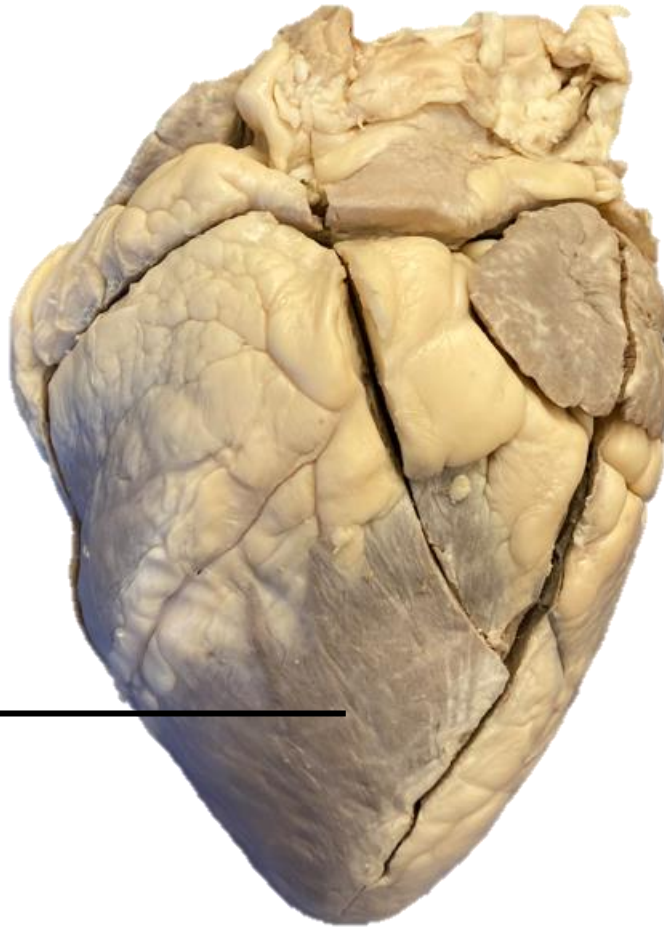

Endocardium





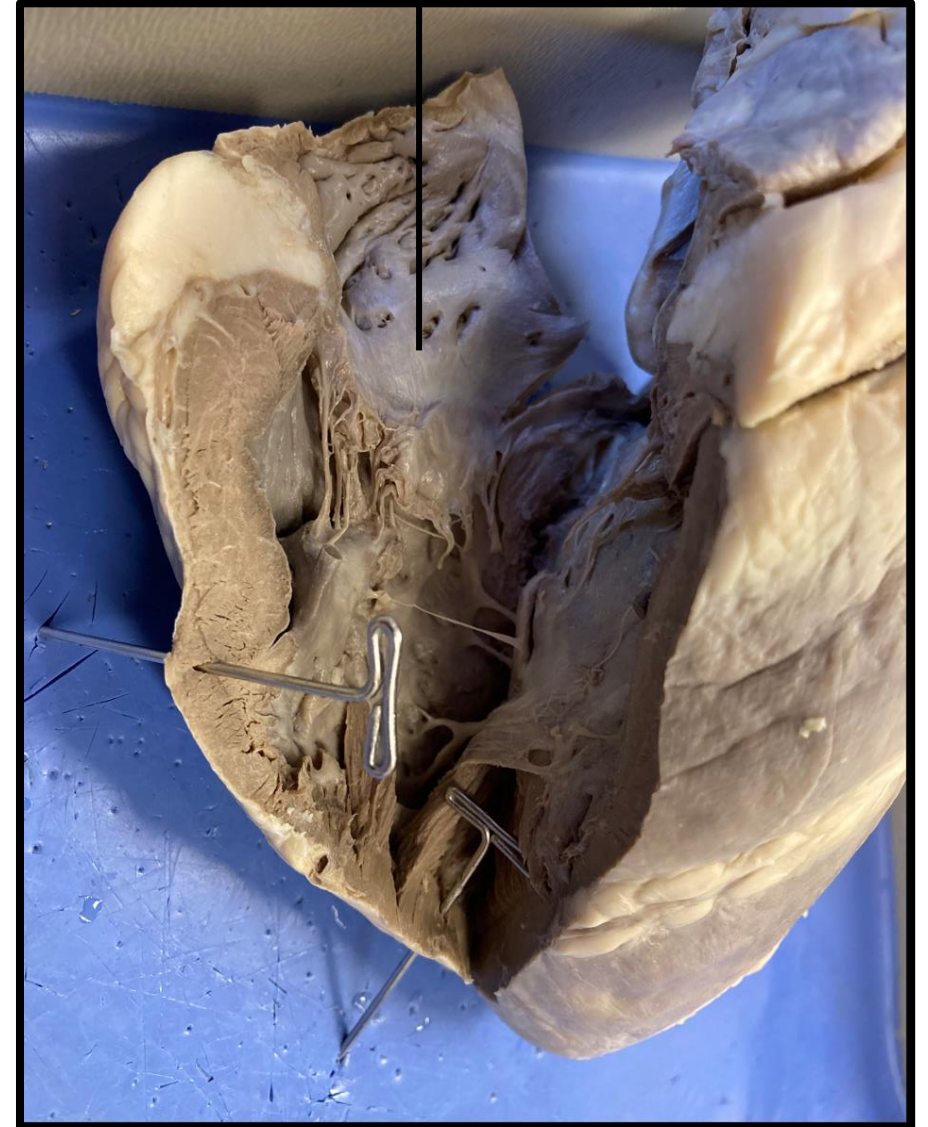

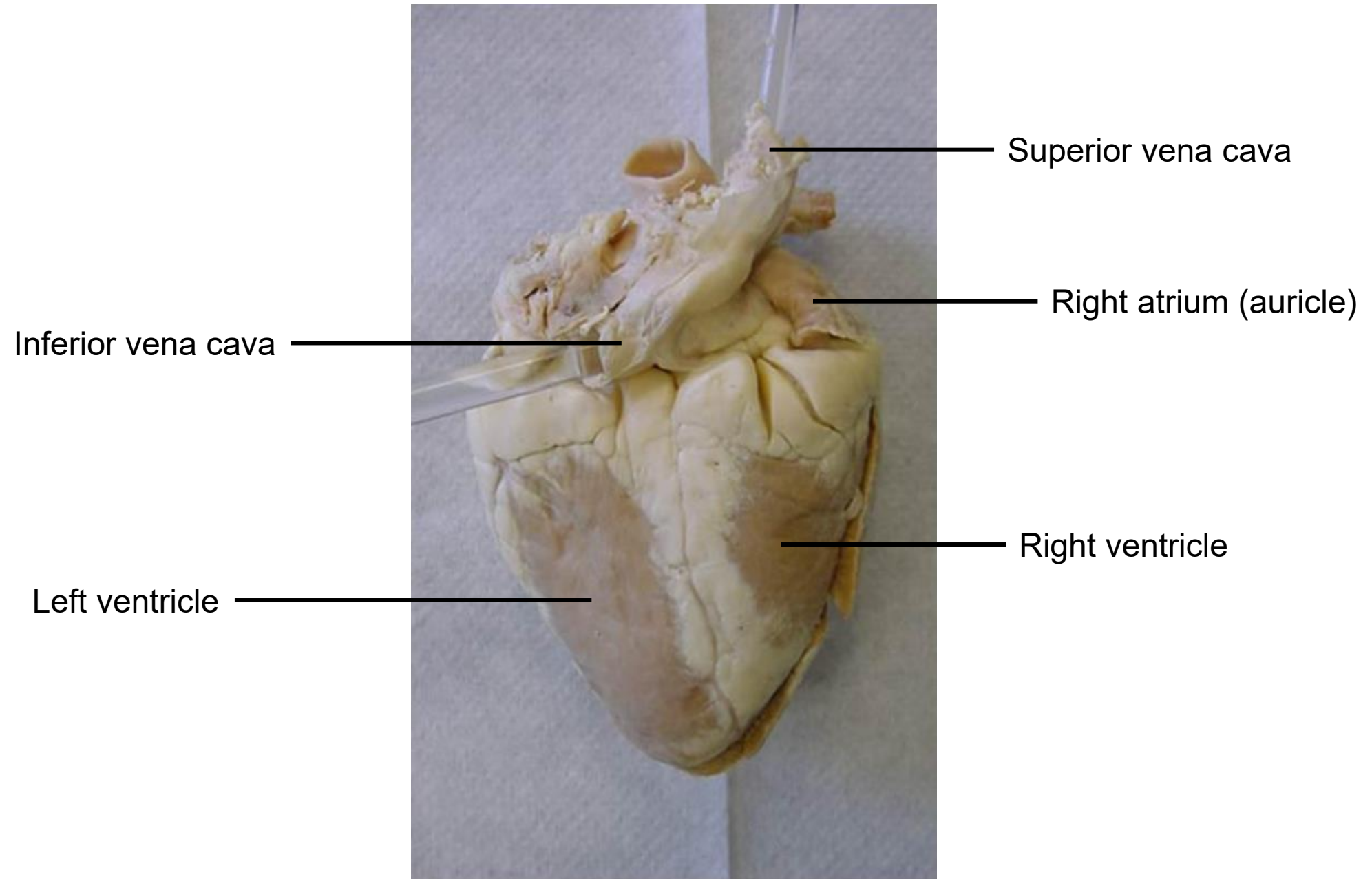

Posterior view



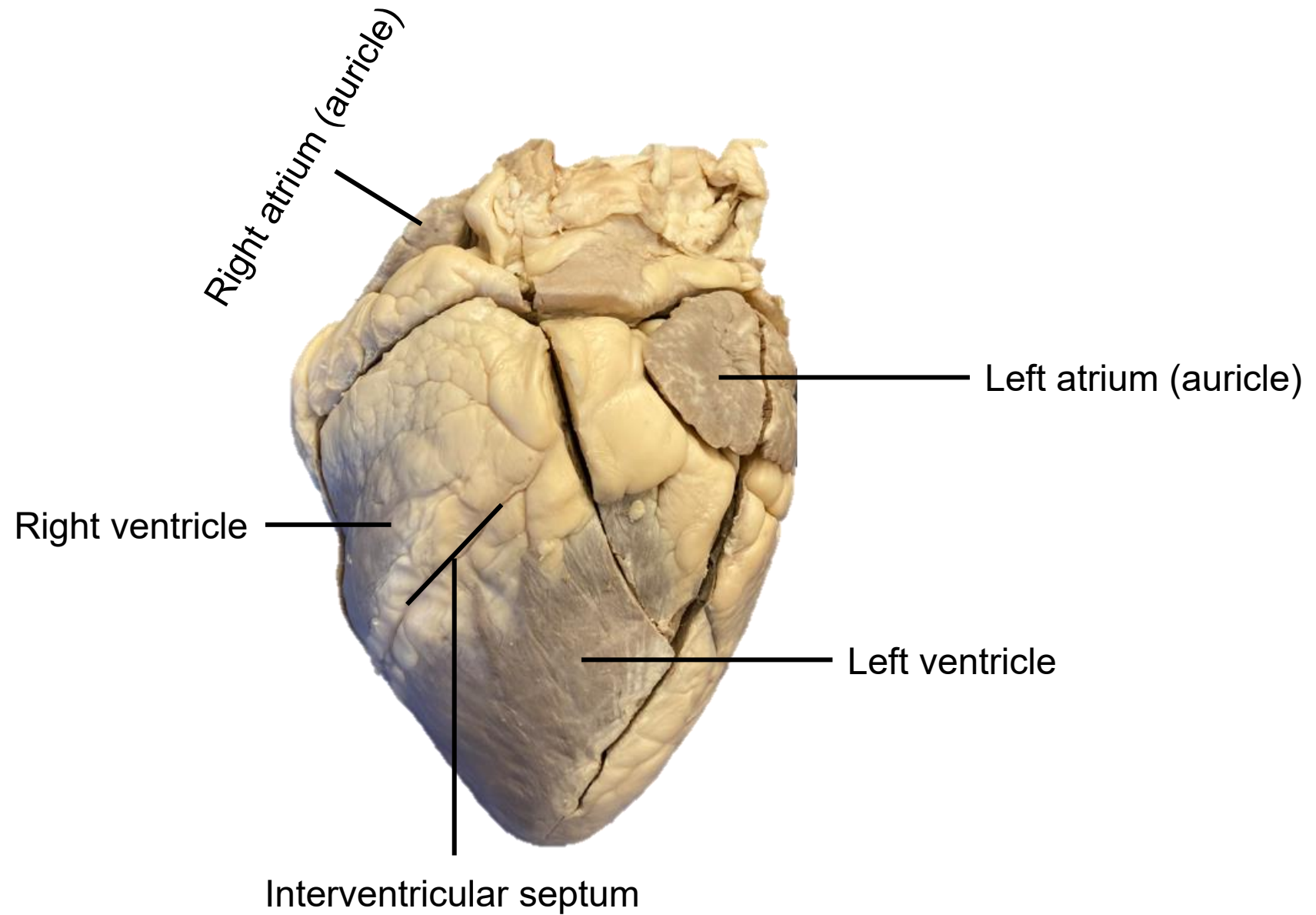

Anterior view

